

Dear Author,

Here are the final proofs of your article. Please check the proofs carefully.

Please note that at this stage you should only be checking for errors introduced during the production process. Please pay particular attention to the following when checking the proof:

- Author names. Check that each author name is spelled correctly, and that names appear in the correct order of first name followed by family name. This will ensure that the names will be indexed correctly (for example if the author's name is 'Patel, J. ', she will be cited as ' Jane Patel ').
- Affiliations. Check that all authors are cited with the correct affiliations, that the author who will receive correspondence has been identified with an asterisk (\*), and that all equal contributors have been identified with a well sign (#).
- Ensure that the main text is complete.
- Check that figures, tables and their legends are included and in the correct order.
- Look to see that queries that were raised during copy-editing or typesetting have been resolved.
- Confirm that all web links are correct and working.
- Ensure that special characters and equations are displaying correctly.
- Check that additional or supplementary files can be opened and are correct.

Changes in scientific content cannot be made at this stage unless the request has already been approved. This includes changes to title or authorship, new results, or corrected values.

### **How to return your corrections**

Returning your corrections via email:

- Annotate the proof PDF with your corrections.
- Remember to include the journal title, manuscript number, and your name when sending your response via email.

After you have submitted your corrections, you will receive email notification from our production team that your article has been published in the final version. All changes at this stage are final. We will not be able to make any further changes after publication.

Kind regards,

# Preoperative 3D model guidance for robotic-partial nephrectomy: a case report of intraoperative vascular injury and its management

Gabriele Volpi<sup>a,\*</sup>, Daniele Amparore<sup>b</sup>, Giovanni Busacca<sup>b</sup>, Alberto Piana<sup>b</sup>, Federico Piramide<sup>b</sup>, Sabrina De Cillis<sup>b</sup>, Cristian Fiori<sup>b</sup>, Francesco Porpiglia<sup>b</sup>, Michele Di Dio<sup>c,#</sup>, Enrico Checcucci<sup>a,#</sup>

<sup>a</sup> Department of Surgery, Candiolo Cancer Institute, FPO-IRCCS, Candiolo, Turin, Italy.

<sup>b</sup> Division of Urology, Department of Oncology, School of Medicine, University of Turin, San Luigi Hospital, Orbassano (Turin), Italy.

<sup>c</sup> Division of Urology, Department of Surgery, Annunziata Hospital, Cosenza, Italy.

This article belongs to the Special Issue: [Nightmare and complex cases in Urology](#)

## Abstract

Partial nephrectomy (PN) is increasingly used in the treatment of renal cell carcinoma and is now considered the “gold standard” treatment for T1 lesions. However, it is still considered a challenging procedure. Several imaging modalities have been tested to improve PN outcomes. One of the most intriguing is 3D reconstruction, which can be used for both preoperative planning and intraoperative decision making. In the following case, we describe an intraoperative vascular injury that occurred during robot-assisted PN (RAPN), despite accurate preoperative 3D-guided planning, and its management. The patient undergoing PN was 57 years old and had an incidental diagnosis of a 17 mm left-sided renal lesion located on the posterior surface of the kidney at the lower pole. Based on the CT scan, a virtual 3D reconstruction was obtained, which highlighted the presence of a saccular dilatation of the main artery. Selective clamping of a segmental artery feeding the posterior surface of the lower pole of the kidney was planned. The RENAL nephrometry and PADUA score were calculated with a value of 4p and 6, respectively. Despite a thorough preoperative planning, a lesion of the dilatation of the main artery was identified with a large bleeding which was managed by global clamping of the kidney followed by selective suturing. In conclusion, PN remains a challenging procedure even for experienced and skilled surgeons. The occurrence of intraoperative complications is not anecdotal. The introduction of the robotic console and new intraoperative tools such as 3D models have reduced the risk of adverse events, but their complete elimination is still utopian due to the extreme complexity of the procedure.

**Keywords:** Robotic partial nephrectomy; 3D models; nightmares; kidney cancer

## Introduction

Nephron-sparing surgery (NSS) is being increasingly ad-

opted for the treatment of renal cell carcinoma and is now considered the “gold standard” treatment for T1 lesions [1]. Indeed, in such tumors, the oncologic outcomes of NSS are similar to those of radical nephrectomy (RN) [1], with better functional recovery [2]. However, this procedure has historically been considered challenging and reserved for skilled and experienced surgeons, mainly due to safety concerns: Indeed, PN is associated with a higher incidence of postoperative complications compared to RN, especially the most severe ones (Clavien-Dindo classification grade  $\geq 3$ ) [3]. In recent years, the increasing use of the robotic platform has allowed to improve the perioperative outcomes of partial nephrectomy (PN) [4]. However, despite technical and technological developments, the ap-

# These authors contributed equally to the first authorship.

\* Corresponding author: Gabriele Volpi

Mailing address: Department of Surgery, Candiolo Cancer Institute, FPO-IRCCS, Strada Provinciale 142, km 3,95 10060 Candiolo, Turin, Italy.

Email: [gabriele.volpi@ircc.it](mailto:gabriele.volpi@ircc.it)

Received: 19 January 2023 / Revised: 27 April 2023

Accepted: 05 May 2023 / Published: XX June 2023

proach to complex tumors remains an open question. The complexity of the procedure can be increased by several factors, such as the presence of endophytic lesions, which are difficult to visualize on the organ surface, the location on the posterior surface of the kidney, which requires medialization and rotation of the organ before starting the resection phase, and finally the complexity of the renal pedicle. In recent years, several imaging modalities have been tested to improve PN outcomes [5-8]. Among them, one of the most intriguing is certainly the 3D reconstruction, which can be used for both preoperative planning and intraoperative decision making [9].

Herein, we present a case report of intraoperative vascular injury that occurred during robot-assisted PN (RAPN) despite accurate preoperative 3D-guided planning and its management.

## Case report

### 3D models creation

Specifically for this clinical case, we created a 3D reconstruction of the kidney following a rigorous approach [10]. The first step is to upload contrast-enhanced computed tomography (C.E. CT) DICOM images to a dedicated and authorized cloud platform ([www.mymedics3d.com](http://www.mymedics3d.com)). Using the visualization software, it is then possible to select and analyze a specific organ, extrapolate the most useful images (e.g., arterial or late phase images of a CT scan), and modify and adjust specific parameters (e.g., image contrast and brightness). This is the “preprocessing” phase. Next, a rendering of the organ is created and segmentation is performed semi-automatically by dedicated software. Finally, the 3D model obtained is carefully analyzed and refined by a biomedical engineer under the supervision of the urologist. The aim is to obtain a highly accurate 3D model that reproduces the organ, the lesion, the vessels and the intraparenchymal structures. The final steps in the process are the creation of a transcription code to visualize the reconstruction in an interactive 3D PDF format. Then, on the same cloud platform, virtual reconstructions can be downloaded and viewed for both preoperative planning and intraoperative decision making.

The production of such models requires close cooperation between urologists, radiologists and dedicated bioengineers. The current price for each model is around 800 euros, while the entire production process takes around 48 hours. In the near future, part of the process will be automated, which will reduce both the cost and the time required to produce the models. These improvements will further expand the applications and availability of this technology, making it virtually “on-demand” in the operating room, based on surgeons’ requests.

### Case description

We present the case of a non-smoking 57-year-old woman with a history of hypertension who was referred to our urology department for recurrent cystitis and a single epi-

sode of hematuria. For the diagnostic evaluation, she underwent cystoscopy, which revealed no suspicious bladder lesion, and C.E. CT, which showed a 17 mm inhomogeneous lesion on the posterior surface of the lower pole of the left kidney that warranted further evaluation. The patient then underwent Magnetic Resonance Imaging (MRI), which confirmed the presence of a suspicious lesion that warranted surgical treatment. The patient was then scheduled for a robot-assisted partial left nephrectomy (RAPN). The patient had a BMI of 33.1 and a Charlson’s Comorbidity Index of 3. Preoperative serum creatinine and eGFR were 0.92 mg/dL and 62.9 mL/min/1.73m<sup>2</sup>, respectively. Preoperatively, the CT scan (Figure 1) was carefully evaluated and a 3D virtual reconstruction of the case was obtained (Figure 2) using the technique described above. The 3D model showed the presence of two renal arteries: the main one directed to the hilum and a second collateral artery directed to the anterior surface of the lower pole of the kidney, both originating from the aorta. The main artery was characterized by a saccular dilatation just proximal to a bifurcation for the segmental arteries. Based on the 3D model obtained, selective clamping of the inferior branch of the main artery bifurcation was planned preoperatively to minimize the impact of ischemic damage on postoperative renal function. RENAL nephrometry and PADUA score were calculated with a value of 4p and 6, respectively. Based on these results, we decided to use the 3D model for preoperative planning only.

For the surgical procedure, the patient was placed in a 45° flank position and four 8 mm trocars were placed in the classic configuration for transperitoneal RAPN. Two additional ports were placed for the assistant, one of 5 mm and one of 12 mm. The daVinci Xi surgical system was then docked and surgery commenced. The Toldt fascia was incised allowing medialization of the descending colon and identification and isolation of the renal pelvis. The left ureter was identified, followed by the renal pedicle. The isolation of the kidney was then continued cranially and posteriorly, identifying the lesion on the posterior surface with a predominantly exophytic aspect.



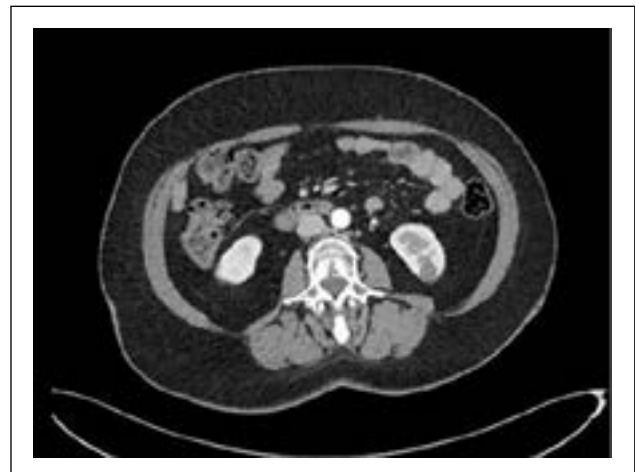

**Figure 1.** C.E. CT showing the presence of an inhomogeneous lesion on the posterior surface of the lower pole of the left kidney.



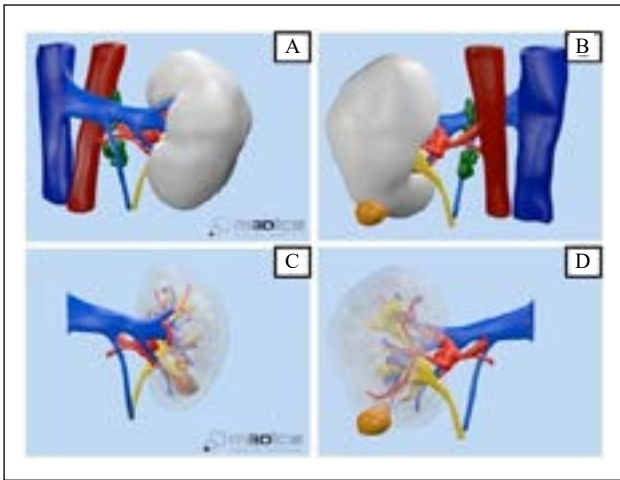

**Figure 2.** The 3D model obtained from the preoperative CT: (A) anterior view of the kidney; (B) posterior view of the kidney; (C) anterior view of the kidney with parenchymal transparency; (D) posterior view of the kidney and its vessels, saccular dilatation of the main artery.

We then proceeded with the dissection of the renal hilum, a critical step in the procedure (Figure 3A). During the dissection of the arterial vessel directed to the lower pole of the kidney, a focal lesion of the saccular dilatation of the main artery was noted (Figure 3B). A continuous hemorrhage was subsequently observed (Figure 4A). A Weck clip was timely placed proximal to the bleeding site, stopping the massive hemorrhage. The surgeon then placed a vascular clamp on the healthy renal artery upstream of the vascular injury, providing global vascular clamping of the kidney (Figure 4B). The lesion was then enucleated and the renal cortex sutured with 0 monofilament suture anchored with Weck clips. The lesion was placed in an endobag. The vascular defect was then thoroughly sutured with a 4-0 Prolene suture anchored with absorbable suture clips (Lapra-Ty<sup>R</sup>) (Figure 4C). The vascular clamp was removed to verify the watertight closure of the arterial defect. Finally, indocyanine green was injected to verify complete revascularization of the kidney (Figure 4D). The warm ischemia time was 21 minutes. An independent drain was placed through the most caudal robotic port. Estimated blood loss (EBL) was 400 mL.

During the hospitalization, the patient did not require any blood transfusion. Blood tests showed substantial stability of hemoglobin levels. The patient was mobilized on

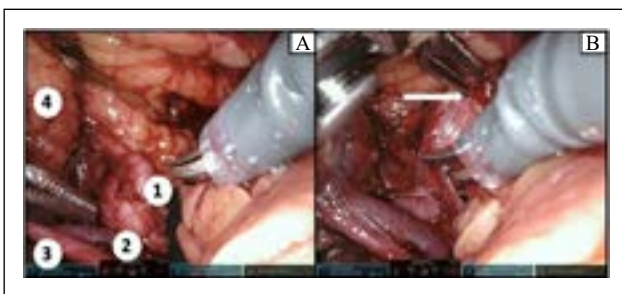

**Figure 3.** Intraoperative view of the renal pedicle: (A) Dissection of various structures: 1) dilatation of the main artery; 2) renal vein; 3) ureter; 4) kidney; (B) the dilatation of the main artery is inadvertently injured by the robotic grasp.

the second postoperative day (POD). On the third POD, the patient underwent C.E. CT, which showed no contrast leakage at the level of the left renal pedicle. Finally, the patient was discharged on the fourth POD. No late postoperative complications were noted. At final pathology, the lesion was characterized as pT1a type 1 papillary renal cell carcinoma. The patient underwent C.E. CT at 6 and 12 months after surgery, and no evidence of local or distant recurrence was observed. Serum creatinine was stable at 0.95 mg/dL and post-operative eGFR was 60.6 mL/min/1.73 m<sup>2</sup>.

## Discussion

PN has historically been considered a challenging procedure, but in recent years, with the introduction of the robotic console and refinement of surgical techniques, the organ-sparing approach has been widely adopted and is now considered the first-line indication for cT1 renal tumors [1].



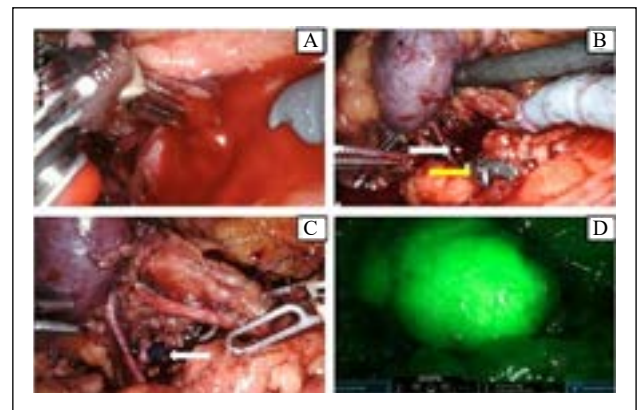

**Figure 4.** (A) Artery's violation caused immediate massive hemorrhage; (B) a Weck clip (white arrow) is quickly placed upstream of the bleeding site, stopping the bleeding. A vascular clamp (yellow arrow) is then placed on the healthy renal artery, allowing the surgeon to perform the subsequent vascular suture; (C) a single monofilament running suture is placed over the injured segment of the artery. At the end of the procedure, the suture is secured with a resorbable clip (white arrow); (D) indocyanine green is injected to verify complete revascularization of the kidney.

However, the occurrence of intraoperative complications in PN is not an anecdotal event. As reported in the RECORD1 project, which collected data on partial nephrectomies performed in Italy between 2009 and 2012 using different surgical approaches (laparoscopic, open and robotic), the rate of intraoperative complications was 5% [11]. On the other hand, RAPN allows to reduce this risk to 2.6% of the procedures [12]. Focusing on vascular injury, this adverse event occurred in approximately 1% of the procedures and was usually managed with direct suture of the bleeding vessel, while conversion to radical nephrectomy was rarely performed [11].

The complication rate of RAPN is influenced by several factors, such as the skill of the surgeon and the aspect

of the tumor. Surgical experience is certainly associated with a progressive decrease in complications, as has been widely demonstrated. In fact, Mottrie *et al.* showed that increasing surgeon experience was correlated with a progressive decrease in warm ischemia time, total operative time, and EBL [13]. These findings were confirmed by both Mathieu *et al.* and Ficarra *et al.* who highlighted that the relative risk of perioperative complications was 2.14 and 2.99 for the first 20 and 30 cases, respectively [14, 15]. In addition, some non-modifiable factors such as lesion characteristics are also associated with the occurrence of surgical complications. In fact, two scores have been validated to define tumor complexity: the RENAL nephrometry score and the PADUA classification. These scores showed a correlation with the occurrence of surgical complications during PN, with a four times higher risk of adverse events in case of RENAL score > 9 or PADUA > 10 [16]. Specifically for the robotic approach, the RENAL score seems to be associated with higher overall and major complication rates. In fact, Tanagho *et al.* demonstrated that in patients undergoing RAPN, increasing RENAL scores of 4-6, 7-9, and 10-12 were associated with progressively increasing complication rates of 11, 18, and 23%, respectively [12]. These results were confirmed by Simhan *et al.* who highlighted that in patients undergoing PN, of which almost 50% underwent RAPN, RENAL scores of 4-6, 7-9, and 10-12 were associated with progressively increasing major complication rates of 6, 11, and 22%, respectively [17]. Finally, tumor size was also found to be an independent predictor of complications, with a small but statistically significant correlation with perioperative complications after RAPN [16].

In recent years, the introduction of the use of 3D virtual models has further improved the accuracy of predicting complications of the above classifications. In fact, our group demonstrated that in a cohort of 101 patients, the preoperative assessment of PADUA and RENAL nephrometry scores with the 3D reconstructions showed a downgrading in 48.5% and 52.4% of cases, respectively, compared to those defined based on two-dimensional imaging. Similar results were obtained for the nephrometry categories. It is important to emphasize that 3D-based nephrometry scores and categories showed a higher accuracy in predicting postoperative complications compared to those based on two-dimensional imaging [18].

In addition, the use of 3D virtual models has refined the ability to understand the surgical anatomy before and during PN, with the goal of improving both the oncologic and functional outcomes of the surgical procedure. 3D models can be used during preoperative planning as well as during the intraoperative decision-making process. Throughout the intraoperative phase, 3D models can be used in a cognitive manner, consulting the 3D model in real time on a digital support placed next to the robotic console, or for augmented reality (AR) procedures, overlaying the 3D reconstruction on the patient's real anatomy. Our group has already published several experiences with these technologies, showing promising results. In fact, we have highlighted that preoperative planning with 3D reconstructions

determines a better grasp of the vascular anatomy, reducing the rate of global clamping. In a previously published study comparing RAPN performed with and without 3D reconstructions, we demonstrated that a significantly higher rate of patients underwent global ischemia in the no 3D group (80.6% vs. 23.8%) [19]. Furthermore, in the 3D group, 90.5% of the procedures were performed with an intraoperative approach to the renal pedicle according to the preoperative plan. In these cases, the tumor resection bed was almost completely bloodless, indicating an effective selection of the clamped arterial branch. Further evidence of successful clamping was obtained with near-infrared fluorescence, confirming our findings.

Regarding the use of 3D models in AR procedures, we have demonstrated their usefulness in the identification of complex tumors, especially endophytic or posteriorly located lesions during transperitoneal PN, which resulted in an easier and faster procedure [20]. In addition, the 3D models allowed the identification of "hidden" intraparenchymal structures such as vessels and calyces, allowing selective management during the resection phase of the procedure. Moreover, such structures were also identified at the end of the excision phase, at the level of the resection bed, allowing the execution of dedicated sutures of both vessels and calyces in case of injury.

Notwithstanding the low clinical evidence of our work, these experiences demonstrate how nephrometry scores and the use of 3D model might help to improve the management of renal cell carcinoma candidates for NSS. However, PN is still a challenging procedure and the risk of surgical complications is always present.

## Conclusions

PN remains a challenging procedure even for experienced and skilled surgeons, and the occurrence of intraoperative complications is not uncommon. The introduction of the robotic console and the use of 3D virtual models have reduced the risk of adverse events, but they will never be eliminated due to the intrinsic complexity of certain renal lesions and the heterogeneity of the vascular anatomy.

## Declarations

**Financial support and sponsorship:** None.

**Conflicts of interest:** The authors report no conflicts of interest.

**Ethical approval and consent to participate:** All procedures performed in studies involving human participants were in accordance with the ethical standards of the institutional and/or national research committee and with the 1964 Helsinki declaration and its later amendments or comparable ethical standards. Informed consent was obtained from the patient.

**Availability of data and materials:** Not applicable.

## References

1. Ljungberg B, Albiges L, Abu-Ghanem Y, Bedke J, Capitanio U, Dabestani S, et al. European Association of Urology Guidelines on Renal Cell Carcinoma: The 2022 Update. *Eur Urol*, 2022, 82(4): 399-410. [Crossref]
2. Scosyrev E, Messing EM, Sylvester R, Campbell S, & Van Poppel H. Renal function after nephron-sparing surgery versus radical nephrectomy: results from EORTC randomized trial 30904. *Eur Urol*, 2014, 65(2): 372-377. [Crossref]
3. Hadjipavlou M, Khan F, Fowler S, Joyce A, Keeley FX, & Sriprasas S. Partial vs radical nephrectomy for T1 renal tumours: an analysis from the British Association of Urological Surgeons Nephrectomy Audit. *BJU Int*, 2016, 117(1): 62-71. [Crossref]
4. Leow JJ, Heah NH, Chang SL, Chong YL, & Png KS. Outcomes of Robotic versus Laparoscopic Partial Nephrectomy: an Updated Meta-Analysis of 4,919 Patients. *J Urol*, 2016, 196(5): 1371-1377. [Crossref]
5. Secil M, Elibol C, Aslan G, Kefi A, Obuz F, Tuna B, et al. Role of intraoperative US in the decision for radical or partial nephrectomy. *Radiology*, 2011, 258(1): 283-290. [Crossref]
6. Qin B, Hu H, Lu Y, Wang Y, Yu Y, Zhang J, et al. Intraoperative ultrasonography in laparoscopic partial nephrectomy for intrarenal tumors. *PLoS One*, 2018, 13(4): e0195911. [Crossref]
7. Krane LS, Manny TB, & Hemal AK. Is near infrared fluorescence imaging using indocyanine green dye useful in robotic partial nephrectomy: a prospective comparative study of 94 patients. *Urology*, 2012, 80(1): 110-116. [Crossref]
8. Veccia A, Antonelli A, Hampton LJ, Greco F, Perdonà S, Lima E, et al. Near-infrared Fluorescence Imaging with Indocyanine Green in Robot-assisted Partial Nephrectomy: Pooled Analysis of Comparative Studies. *Eur Urol Focus*, 2020, 6(3): 505-512. [Crossref]
9. Porpiglia F, Amparore D, Checcucci E, Autorino R, Manfredi M, Iannizzi G, et al. Current Use of Three-dimensional Model Technology in Urology: A Road Map for Personalised Surgical Planning. *Eur Urol Focus*, 2018, 4(5): 652-656. [Crossref]
10. Checcucci E, Amparore D, Pecoraro A, Peretti D, Aimar R, S DEC, et al. 3D mixed reality holograms for preoperative surgical planning of nephron-sparing surgery: evaluation of surgeons' perception. *Minerva Urol Nephrol*, 2021, 73(3): 367-375. [Crossref]
11. Minervini A, Mari A, Borghesi M, Antonelli A, Bertolo R, Bianchi G, et al. The occurrence of intraoperative complications during partial nephrectomy and their impact on postoperative outcome: results from the RECORd1 project. *Minerva Urol Nephrol*, 2019, 71(1): 47-54. [Crossref]
12. Tanagho YS, Kaouk JH, Allaf ME, Rogers CG, Stifelman MD, Kaczmarek BF, et al. Perioperative complications of robot-assisted partial nephrectomy: analysis of 886 patients at 5 United States centers. *Urology*, 2013, 81(3): 573-579. [Crossref]
13. Larcher A, Muttin F, Peyronnet B, De Naeyer G, Khene ZE, Dell'Oglio P, et al. The Learning Curve for Robot-assisted Partial Nephrectomy: Impact of Surgical Experience on Perioperative Outcomes. *Eur Urol*, 2019, 75(2): 253-256. [Crossref]
14. Mathieu R, Verhoest G, Droupy S, de la Taille A, Bruyere F, Doumerc N, et al. Predictive factors of complications after robot-assisted laparoscopic partial nephrectomy: a retrospective multicentre study. *BJU Int*, 2013, 112(4): E283-289. [Crossref]
15. Ficarra V, Bhayani S, Porter J, Buffi N, Lee R, Cestari A, et al. Predictors of warm ischemia time and perioperative complications in a multicenter, international series of robot-assisted partial nephrectomy. *Eur Urol*, 2012, 61(2): 395-402. [Crossref]
16. Hew MN, Baseskioglu B, Barwari K, Axwijk PH, Can C, Horenblas S, et al. Critical appraisal of the PADUA classification and assessment of the R.E.N.A.L. nephrometry score in patients undergoing partial nephrectomy. *J Urol*, 2011, 186(1): 42-46. [Crossref]
17. Simhan J, Smaldone MC, Tsai KJ, Canter DJ, Li T, Kutikov A, et al. Objective measures of renal mass anatomic complexity predict rates of major complications following partial nephrectomy. *Eur Urol*, 2011, 60(4): 724-730. [Crossref]
18. Porpiglia F, Amparore D, Checcucci E, Manfredi M, Stura I, Migliaretti G, et al. Three-dimensional virtual imaging of renal tumours: a new tool to improve the accuracy of nephrometry scores. *BJU Int*, 2019, 124(6): 945-954. [Crossref]
19. Porpiglia F, Fiori C, Checcucci E, Amparore D, & Bertolo R. Hyperaccuracy Three-dimensional Reconstruction Is Able to Maximize the Efficacy of Selective Clamping During Robot-assisted Partial Nephrectomy for Complex Renal Masses. *Eur Urol*, 2018, 74(5): 651-660. [Crossref]
20. Porpiglia F, Checcucci E, Amparore D, Piramide F, Volpi G, Granato S, et al. Three-dimensional Augmented Reality Robot-assisted Partial Nephrectomy in Case of Complex Tumours (PADUA  $\geq 10$ ): A New Intraoperative Tool Overcoming the Ultrasound Guidance. *Eur Urol*, 2020, 78(2): 229-238. [Crossref]

**Cite this article as:** Volpi G, Amparore D, Busacca G, Piana A, Piramide F, Cillis SD, et al. Preoperative 3D model guidance for robotic-partial nephrectomy: a case report of intraoperative vascular injury and its management *Uro-Technology Journal*, 2023, 7(2): xx-xx. doi: x x x x x x x

## Author Query Form

Dear Author,

During the copy-editing of your paper, the following queries arose.

Please refer to the query reference call out numbers in the page proofs and respond to each by marking the necessary comments using the PDF annotation tools.

Please remember illegible or unclear comments and corrections may delay publication.

Many thanks for your assistance.

QueryReference	Query	Remark
Q1	Please check that all author information is correct?	
Q2	Please confirm that the <b>corresponding author's address</b> is correct?	
Q3	Please check if the <b>Table</b> and <b>Figure</b> are correct?	
Q4	Please confirm whether there are any content and spelling errors in the full text?	
Q5	Please check if the <b>References</b> are correct?	