

Dear Author,

Here are the final proofs of your article. Please check the proofs carefully.

Please note that at this stage you should only be checking for errors introduced during the production process. Please pay particular attention to the following when checking the proof:

- Author names. Check that each author name is spelled correctly, and that names appear in the correct order of first name followed by family name. This will ensure that the names will be indexed correctly (for example if the author's name is 'Patel, J.', she will be cited as 'Jane Patel').
- Affiliations. Check that all authors are cited with the correct affiliations, that the author who will receive correspondence has been identified with an asterisk (*), and that all equal contributors have been identified with a well sign (#).
- Ensure that the main text is complete.
- Check that figures, tables and their legends are included and in the correct order.
- Look to see that queries that were raised during copy-editing or typesetting have been resolved.
- Confirm that all web links are correct and working.
- Ensure that special characters and equations are displaying correctly.
- Check that additional or supplementary files can be opened and are correct.

Changes in scientific content cannot be made at this stage unless the request has already been approved. This includes changes to title or authorship, new results, or corrected values.

How to return your corrections

Returning your corrections via email:

- Annotate the proof PDF with your corrections.
- Remember to include the journal title, manuscript number, and your name when sending your response via email.

After you have submitted your corrections, you will receive email notification from our production team that your article has been published in the final version. All changes at this stage are final. We will not be able to make any further changes after publication.

Kind regards,



DOI: 10.31491/UTJ.2023.06.xxx



Creative Commons 4.0

Robotic-assisted partial nephrectomy nightmare: poor clamping and tumor rupture

Artur de Oliveira Paludo^{a, b, c, *}, Pedro Glusman Knijnik^{b, c}, Dorival Manrique Duarte Jr^{a, b}, Elio Mazzone^d, Stefano Puliatti^e, André Kives Berger^{a, b, c}, Brasil Silva Neto^{a, b, c}, Milton Berger^{a, b, c}

- ^a Hospital Moinhos de Vento-Rua Ramiro Barcelos, Porto Alegre, Rio Grande do Sul, Brazil.
- ^b Universidade Federal do Rio Grande do Sul, Porto Alegre, Rio Grande do Sul, Brazil.
- $^{\circ}$ Hospital de Clínicas de Porto Alegre, Porto Alegre, Rio Grande do Sul, Brazil.
- ^d Department of Urology, San Raffaele Hospital, Milan, Italy.
- ^e Department of Urology, University of Modena and Reggio Emilia, Modena, Italy.

This article belongs to the Special Issue: Nightmare and complex cases in Urology

Abstract

An 82-year-old Caucasian male patient was referred to our center because of the incidental finding of a nodule in the middle third of the right kidney during a screening abdominal ultrasound. No local or systemic symptom could be associated with the renal mass on initial evaluation. The patient underwent an abdominal contrastenhanced CT scan, which revealed a mass in the outer middle third of the right kidney measuring 4.5 × 3.5 cm, predominantly exophytic, with contact to the collecting system and an enhancement pattern suspicious for primary renal malignancy. Tumor complexity was classified as PADUA score 9 and Renal Score 9x. Clinical stage was cT1bN0M0. Total procedure time was 130 min. Estimated blood loss was 800 mL and warm ischemia time was 24 min. Intraoperative complications were tumor rupture and increased bleeding. The postoperative course was uneventful. Meticulous preoperative planning including contrast enhanced CT with 1 mm thick slices and 3D reconstruction imaging is critical. Comprehensive dissection of the renal hilum must be performed to access the exact number of vessels vascularizing the kidney and to provide adequate ischemia of the renal parenchyma for clean visualization during tumor resection to avoid nightmares such as positive margins and tumor rupture.

Keywords: Partial nephrectomy, robotic surgery, complications

Introduction

Partial nephrectomy is the optimal surgical strategy for T1a renal masses [1]. In recent years, thanks to the evolution of the technique and the progressive implementation of robotic surgery, it has been possible to safely expand the indications for partial nephrectomy to patients with larger tumors, namely T1b and/or T2 [2].

However, careful preoperative planning is necessary to

phasic, contrast-enhanced computed tomography (CT) with 1 mm thick slices is fundamental for understanding the vascular anatomy and for performing reliable 3D reconstruction, which, when available, is a key tool to support surgical planning. This type of reconstruction allows us to accurately study the anatomical nuances of different cases that will be encountered intraoperatively in each different surgery. Also, a magnetic resonance image can add valid information about the involvement of structures adjacent to the tumor and venous thrombus [3].

achieve good postoperative and oncologic outcomes. Tri-

Despite all this careful preoperative planning, technical and surgical difficulties can arise during robotic-assisted partial nephrectomy (RAPN), some of which can be a nightmare if not properly managed. One of the most unwanted intraoperative complications is bleeding, which can occur due to inadequate arterial or venous preparation and clamping. Tumor rupture is another complication that

* Corresponding author: Artur de Oliveira Paludo Mailing address: Hospital Moinhos de Vento, Rua Tiradentes 333, 12° andar, Porto Alegre, Rio Grande do Sul, Brazil. Email: arturpaludo@gmail.com

Received: 08 March 2023 / Revised: 02 April 2023 Accepted: 06 April 2023 / Published: XX June 2023 should always be avoided due to the risk of contamination and consequently tumor recurrence [4].

Case report

In this case report, an 82-year-old Caucasian male patient was referred to our center because of the incidental finding of a nodule in the middle third of the right kidney on an abdominal ultrasound performed for screening purposes. No local or systemic symptom could be associated with the renal mass on initial evaluation. The patient's medical history included a surgical procedure for aortic valve replacement and myocardial revascularization with subsequent need for percutaneous right coronary angioplasty. Comorbidities included chronic heart failure with low functional capacity (NYHA class II), hypertension, and dyslipidemia (both controlled with medical therapy). Physical examination was unremarkable for palpable flank masses or other findings. His body mass index was 24.5 kg/m². The patient had stage IIIb chronic kidney disease prior to surgery (eGFR = $43 \text{ mL/min/1.73m}^2$ estimated by the 2021 CKD-EPI creatinine equation [5]). Urinalysis showed no hematuria, proteinuria or other abnormalities. All other biochemical tests were normal.

Tumor Nephrometric Characterization

The patient underwent an abdominal contrast-enhanced CT scan to better define the lesion, which revealed a mass in the outer middle third of the right kidney measuring 4.5 × 3.5 cm, predominantly exophytic, with contact to the collecting system and an enhancement pattern suspicious for primary renal malignancy. Tumor complexity was classified as PADUA score 9 (2 points for "tumor size"; 1 point for "exophytic" rate; 2 points for "collecting system" involvement; 1 point for "sinus" involvement; 1 point for "renal rim"; 2 points for polar location) and Renal Score 9x. Clinical stage was cT1bN0M0.

Preoperative evaluation

The images from the contrast-enhanced CT scan were retrieved in DICOM format and processed in software under development at our institution to obtain a virtual 3D reconstruction of the renal mass and its correlation with major vessels and other important structures (Figure 1).

Surgical technique and setup

(a) Use of the da Vinci Si robotic platform with a fourarm configuration plus two assistant ports [both 12 mm ports, (in this specific case, we used two 12 mm ports for

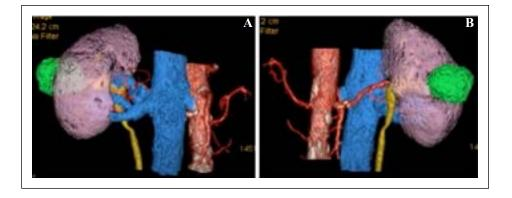

Figure 1. The anterior (A) and posterior (B) aspect of the 3D reconstruction of the tumor and its relationship to the kidney and other key structures.

the assistant to allow him to hem-O-Lok clips from both ports, maximizing patient safety and coordination with the primary surgeon) [6] (Figure 2)];

- (b) Transperitoneal approach;
- (c) Mobilization of right colon and duodenum;
- (d) Psoas identification;
- (e) Dissection and isolation of the hilum;
- (d) Clamping of the main renal artery and vein with bull-dogs;
- (e) Enucleation/enucleoresection strategy;
- (f) Double layer renorrhaphy for renal reconstruction (declamp after medullary layer reconstruction);
- (g) Gerota's closure.

Intra- and post-operative results

Total procedure time was 130 min. Estimated blood loss was 800 mL and warm ischemia time was 24 min. Intraoperative complications were tumor rupture and increased bleeding (Supplementary Video). The postoperative course was uneventful. The urinary catheter was removed 1 day after surgery. On day 2, the surgical drain was removed and the patient was discharged from the hospital in good condition, although he showed a decline in renal function from eGFR 43 mL/min/1.73m² to 26 mL/min/1.73m².

Histopathologic analysis

Sample processing and histopathologic examination were performed by uropathologists according to the standard protocols of our institution. Tumor staging was performed according to the latest TNM criteria, and histopathologic classification was performed according to the latest guidelines of the International Society of Urological Pathology [7, 8]. Histopathologic analysis revealed a renal mass measuring 35 × 30 × 30 mm, G2, renal cell carcinoma, papillary type, with the presence of necrosis in 20% of the neoplasia. Analysis showed no evidence of sarcomatoid/rhabdoid pattern, angiolymphatic invasion, renal capsule infiltration, or perirenal adipose tissue infiltration. The surgical parenchymal and radial margins were free of neoplastic involvement (pT1aNxMx) (Figure 3).

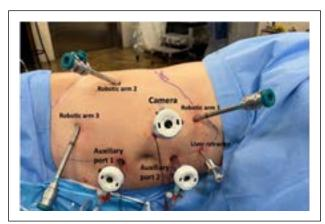

Figure 2. The port placement in our case of robotic-assisted partial nephrectomy (RAPN). The da Vinci Si robotic platform was used with a 30° lens, a four-arm configuration plus two assist ports (both 12 mm ports with 2 gas insufflators).

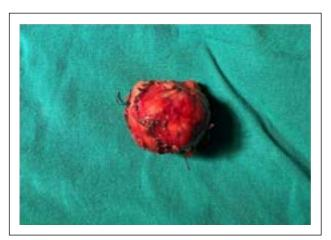

Figure 3. The resected renal lesion was suspicious for renal malignancy. Histopathologic analysis revealed a renal mass measuring $35 \times 30 \times 30$ mm, G2, renal cell carcinoma, papillary type, with the presence of necrosis in 20% of the neoplasia. Margins were free of neoplastic involvement (pT1aNxMx).

Follow-up

At the 6-month follow-up, the patient was asymptomatic and had no postoperative complications. Renal function has returned to baseline levels (eGFR 43 mL/min/1.73m²), and the contrast-enhanced CT scan 6 months after surgery showed no evidence of local or systemic recurrence.

Discussion

During the last decade, the prevalence of renal tumors has been increasing, and more challenging cases are being performed, potentially increasing the risk of perioperative complications [9]. In this context, several retrospective series have demonstrated that RAPN offers a lower rate of perioperative complications, lower estimated blood loss, and shorter length of stay than open partial nephrectomy (OPN), suggesting that RAPN may be an effective alternative to OPN [10].

To further reduce the risks and complications of a surgical technique, it is important to standardize the outcomes collection. In this regard, Sri *et al.* described the concept of "trifecta" and "pentafecta" with the goal of identifying the most important outcomes of a surgical procedure. Pentafecta was defined as achieving the "trifecta" (namely negative surgical margin, no postoperative complications, and WIT < 25 min) plus over 90% estimated GFR preservation and no CKD stage progression at 1 year [11]. These concepts have been shown to be easily applicable to PN patients and provide an internationally comparable PN outcome as a quality measure.

Despite this premise, complications nightmares can still occur; therefore, regarding intraoperative bleeding, there are some maneuvers that can be useful for its prevention or management. For instance, the "clamp test" consists in clamping the renal artery for 1 to 3 min during the renal artery test ischemia prior to the actual ischemia and tumor resection. The disappearance of blood flow around the renal tumor must be confirmed by color Doppler ultrasound to proceed with the actual ischemia and tumor resection. This practice has been shown to prevent massive bleeding during tumor resection and to avoid dissection of non-feeding arteries around the tumor [12]. Furthermore, Nepple et al. described a comprehensive checklist for intraoperative bleeding control during RAPN clamping [13]. Regarding arterial hemorrhage, the authors suggested that controlled reduction of blood pressure may improve visualization in patients with significant hypertension. Furthermore, another temporizing option is to unclamp the renal vein to allow venous outflow, thus improving visualization of the partial nephrectomy bed. Another tool that can be used is indocyanine green, which is useful to ensure renal ischemia after clamping the renal artery [14]. Regarding the clamping of the renal vein during partial nephrectomy, it depends on the surgeon's preference, but most surgeons agree that we need to clamp the vein only during right partial nephrectomy in tumors adjacent to the renal sinus. In this particular case, clamping of the renal vein without proper arterial clamping probably resulted in increased intraoperative bleeding.

Another feared complication is tumor rupture, especially when there is a cystic component, which is a relatively common situation but with limited oncologic implications [15]. Pradere et al. evaluated a retrospective cohort of patients with cystic tumor rupture and reported that at a median follow-up of 32 months, 5 patients (2.5%) had local recurrence, while progression to metastasis was observed in only 2% of patients [15]. No peritoneal carcinomatosis or port site metastasis was described. Also, no local or metastatic recurrence was reported in the subgroup with intraoperative cyst rupture. Estimated 5-year recurrencefree survival was not significantly different between patients with and without intraoperative cyst rupture at 100% vs. 92.7% (P = 0.2). However, if tumor rupture occurs, it is necessary to avoid extensive contamination of the cavity by aspirating and carefully removing any residual tumor fragments. Irrigation of the area with at least 1 L of saline solution is also indicated.

Several techniques can be used to resect these tumors, ranging from polar nephrectomy, wide resection, enucle-

ation, or pure enucleation, which is the standard in most cases. Minervini *et al.* stated that robotic tumor enucleation is safe and achieves negative surgical margins in the vast majority of patients, even in the case of complete PC invasion [16]. If we have any doubts about the margins after resection, we can perform a biopsy of the tumor bed. Literature shows that in clinical T1b renal cell carcinoma, tumor infiltration on the tumor bed was detected in 6 cases (3.4%) and satellite lesion was detected in 3 cases (1.7%) [17].

We believe that this nightmare was mainly caused by incorrect clamping of the renal pedicle, which led to increased bleeding with poor visualization and tumor rupture. The fact that the tumor had a large area of necrosis may also have facilitated tumor rupture.

A trained and experienced team is essential to avoid and resolve these complications. Two aspirators must be available, as well as extra wires for renorrhaphy. Key points when such complications occur are: to remain calm, but to be effective and quick in tumor resection and renal suturing to avoid extensive bleeding.

Conclusions

Careful preoperative planning, including contrast-enhanced CT with 1-mm-thick slices and 3D reconstruction imaging, is essential. During surgery, a comprehensive dissection of the renal hilum must be attempted to access the exact number of vessels vascularizing the kidney and their bifurcation point to properly evaluate whether clamping of the artery would be sufficient to provide adequate ischemia of the renal parenchyma for clean visualization during tumor resection to avoid nightmares such as positive margins and tumor rupture.

Declarations

Authors' contributions: Study concept and design: Paludo A.

Acquisition of data: Paludo A, Knijnik P, Duarte Jr. D. Analysis and interpretation of data: Paludo A, Berger M, Neto B.

Drafting of the manuscript: Paludo A, Knijnik P. Critical revision of the manuscript for important intellectual content: Paludo A, Mazzone E, Puliatti S, Berger M, Berger A, Neto B.

Statistical analysis: Paludo A.

Supervision: Berger A, Neto B, Berger M.

Financial support and sponsorship: None.

Conflicts of interest: The authors report no conflicts of interest.

Ethical approval and consent to participate: All procedures performed in studies involving human participants were in accordance with the ethical standards of the institutional and/or national research committee and with

the 1964 Helsinki declaration and its later amendments or comparable ethical standards. Informed consent was obtained from the patient.

Availability of data and materials: Not applicable.

References

- Van Poppel H, Da Pozzo L, Albrecht W, Matveev V, Bono A, Borkowski A, et al. A prospective, randomised EORTC intergroup phase 3 study comparing the oncologic outcome of elective nephron-sparing surgery and radical nephrectomy for low-stage renal cell carcinoma. Eur Urol, 2011, 59(4): 543-552. [Crossref]
- Mir MC, Derweesh I, Porpiglia F, Zargar H, Mottrie A, & Autorino R. Partial Nephrectomy Versus Radical Nephrectomy for Clinical T1b and T2 Renal Tumors: A Systematic Review and Meta-analysis of Comparative Studies. Eur Urol, 2017, 71(4): 606-617. [Crossref]
- 3. Abou Elkassem AM, Lo SS, Gunn AJ, Shuch BM, Dewitt-Foy ME, Abouassaly R, *et al.* Role of Imaging in Renal Cell Carcinoma: A Multidisciplinary Perspective. *Radiographics*, 2021, 41(5): 1387-1407. [Crossref]
- Tanagho YS, Kaouk JH, Allaf ME, Rogers CG, Stifelman MD, Kaczmarek BF, *et al.* Perioperative complications of robot-assisted partial nephrectomy: analysis of 886 patients at 5 United States centers. *Urology*, 2013, 81(3): 573-579. [Crossref]
- Inker LA, Eneanya ND, Coresh J, Tighiouart H, Wang D, Sang Y, et al. New Creatinine- and Cystatin C-Based Equations to Estimate GFR without Race. N Engl J Med, 2021, 385(19): 1737-1749. [Crossref]
- Gettman MT, Blute ML, Chow GK, Neururer R, Bartsch G, & Peschel R. Robotic-assisted laparoscopic partial nephrectomy: technique and initial clinical experience with DaVinci robotic system. *Urology*, 2004, 64(5): 914-918.
 [Crossref]
- Srigley JR, Delahunt B, Eble JN, Egevad L, Epstein JI, Grignon D, et al. The International Society of Urological Pathology (ISUP) Vancouver Classification of Renal Neoplasia. Am J Surg Pathol, 2013, 37(10): 1469-1489. [Crossref]
- 8. Delahunt B, Cheville JC, Martignoni G, Humphrey PA, Magi-Galluzzi C, McKenney J, *et al.* The International Society of Urological Pathology (ISUP) grading system for renal cell carcinoma and other prognostic parameters. *Am J Surg Pathol*, 2013, 37(10): 1490-1504. [Crossref]
- 9. Padala SA, Barsouk A, Thandra KC, Saginala K, Mohammed A, Vakiti A, *et al.* Epidemiology of Renal Cell Carcinoma. *World J Oncol*, 2020, 11(3): 79-87. [Crossref]
- Bravi CA, Rosiello G, Mazzone E, Minervini A, Mari A, Di Maida F, et al. The IRON Study: Investigation of Robotassisted Versus Open Nephron-sparing Surgery. Eur Urol Open Sci, 2023, 49: 71-77. [Crossref]
- 11. Sri D, Thakkar R, Patel HRH, Lazarus J, Berger F, McArthur R, et al. Robotic-assisted partial nephrectomy (RAPN) and standardization of outcome reporting: a prospective, observational study on reaching the "Tri-

- fecta and Pentafecta". *J Robot Surg*, 2021, 15(4): 571-577. [Crossref]
- 12. Nohara T, Kadomoto S, Iwamoto H, Yaegashi H, Iijima M, Kawaguchi S, *et al.* Test clamp procedure in robot-assisted partial nephrectomy: is it a safe procedure? *J Robot Surg*, 2022, 16(3): 633-639. [Crossref]
- 13. Nepple KG, Sandhu GS, Rogers CG, Allaf ME, Kaouk JH, Figenshau RS, *et al.* Description of a multicenter safety checklist for intraoperative hemorrhage control while clamped during robotic partial nephrectomy. *Patient Saf Surg*, 2012, 6: 8-15. [Crossref]
- Pandey A, Dell'Oglio P, Mazzone E, Mottrie A, & Geert De N. Usefulness of the Indocyanine Green (ICG) Immunofluorescence in laparoscopic and robotic partial nephrectomy. *Arch Esp Urol*, 2019, 72(8): 723-728.
- 15. Pradere B, Peyronnet B, Delporte G, Manach Q, Khene ZE, Moulin M, *et al.* Intraoperative Cyst Rupture during Partial Nephrectomy for Cystic Renal Masses-Does it Increase the Risk of Recurrence? *J Urol*, 2018, 200(6): 1200-1206. [Crossref]
- 16. Minervini A, Campi R, Di Maida F, Mari A, Montagnani I, Tellini R, *et al.* Tumor-parenchyma interface and long-term oncologic outcomes after robotic tumor enucleation for sporadic renal cell carcinoma. *Urol Oncol*, 2018, 36(12): 527.e521-527.e511. [Crossref]
- 17. Lu Q, Ji C, Zhao X, Fu Y, Guo S, Liu G, *et al*. Histopathologic analysis of tumor bed and peritumoral pseudocapsule after in vitro tumor enucleation on radical nephrectomy specimen for clinical T1b renal cell carcinoma. *Urol Oncol*, 2017, 35(10): 603.e615-603.e620. [Crossref]

Cite this article as: Paludo AO, Knijnik PG, Duarte Jr DM, Mazzone E, Puliatti S, Berger AK, *et al.* Robotic-assisted partial nephrectomy nightmare: poor clamping and tumor rupture *Uro-Technology Journal*, 2023, 7(2): xx-xx. doi: X X X X X X X X X

Author Query Form

Dear Author,

During the copy-editing of your paper, the following queries arose.

Please refer to the query reference call out numbers in the page proofs and respond to each by marking the necessary comments using the PDF annotation tools.

Please remember illegible or unclear comments and corrections may delay publication.

Many thanks for your assistance.

QueryReference	Query	Remark
Q1	Please check that all author information is correct?	
Q2	Please confirm that the corresponding author's address is correct?	
Q3	Please check if the Table and Figure are correct?	
Q4	Please confirm whether there are any content and spelling errors in the full text?	
Q5	Please check if the References are correct?	

